

Dermatological preparations

Sampling



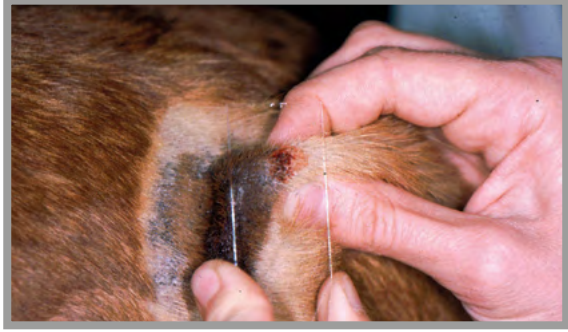

Impression smear
Especially for oozing skin conditions

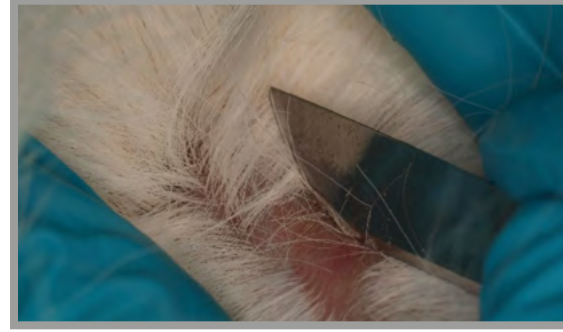

Skin scraping
Especially for the detection of parasites



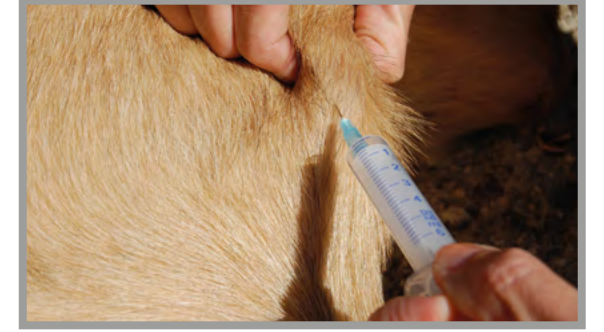

Fine-needle biopsy
With or without aspiration (pustules or masses)

Preparation



Smear

Air-dry

Stain
Rapid stain, e.g. Diff-Quick

and Microscopic Diagnosis



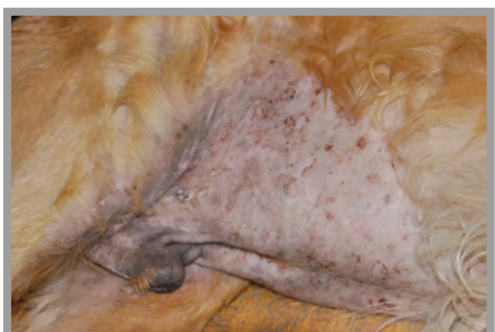

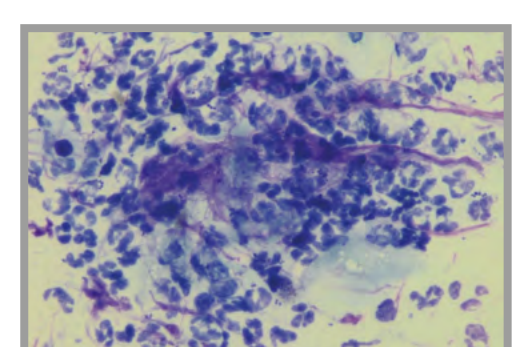

Pyoderma
Degenerate neutrophils and bacterial cocci



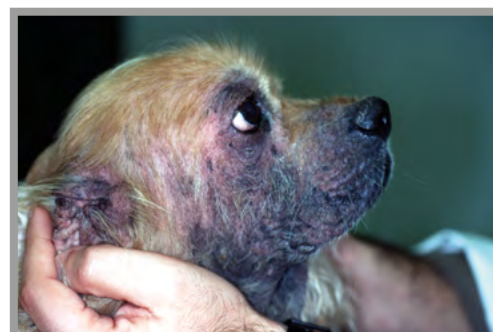

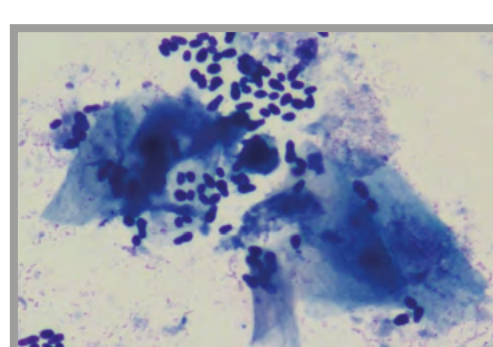

Malassezia dermatitis
Malassezia and keratin flakes



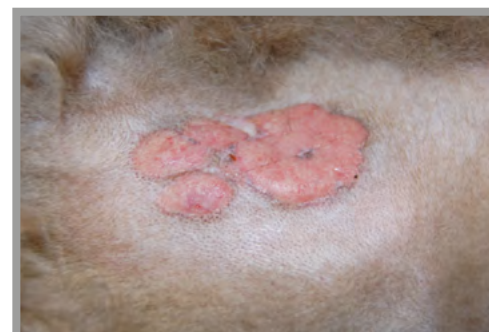

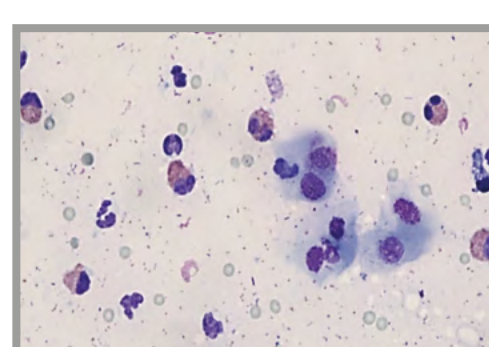

Eosinophilic granuloma, cat
Eosinophils and squamous epithelial cells



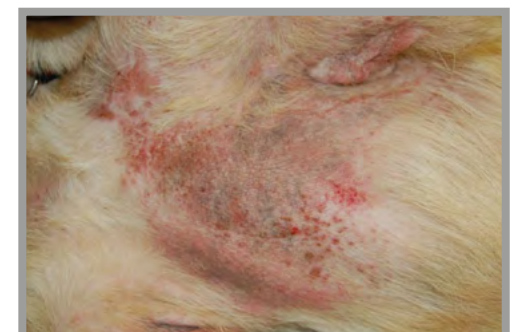

Sarcoptic mange



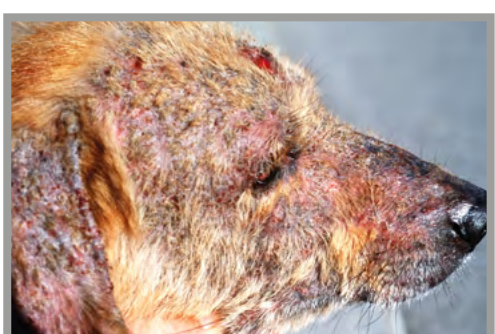

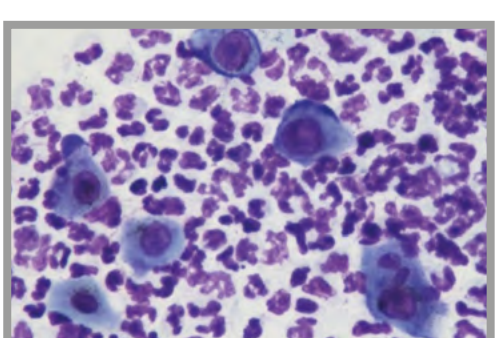

Pemphigus foliaceus
Acantholytic cells and neutrophils



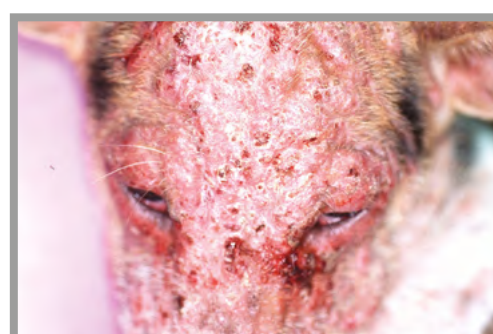

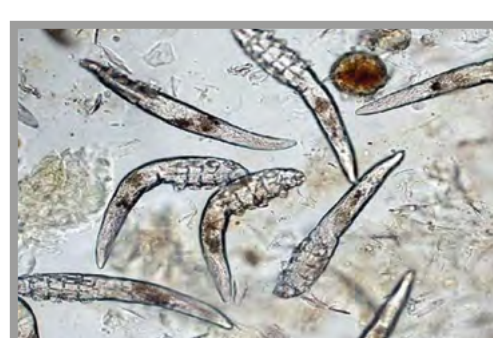

Demodicosis
Demodex mites



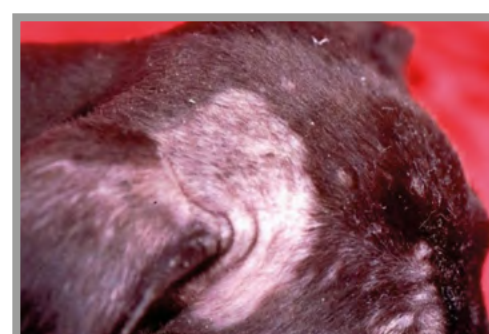

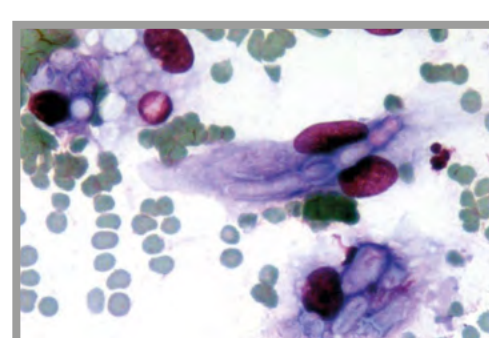

Dermatophytosis
Fungal filaments



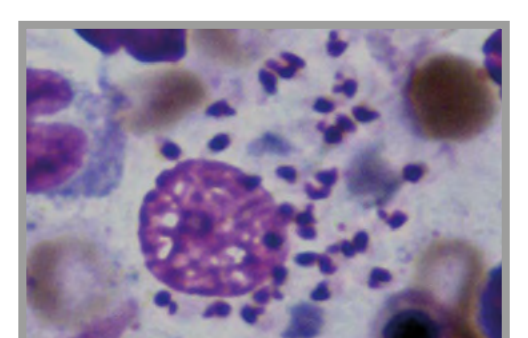

Cutaneous leishmaniasis
Macrophage with *Leishmania*