HAEMATOLOGY

→ Farm animals



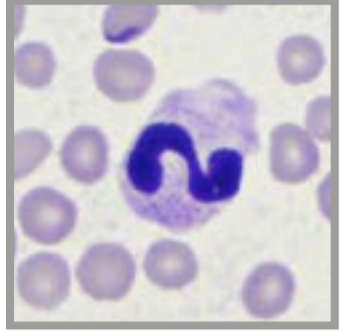

Segmented neutrophil granulocyte, bovine



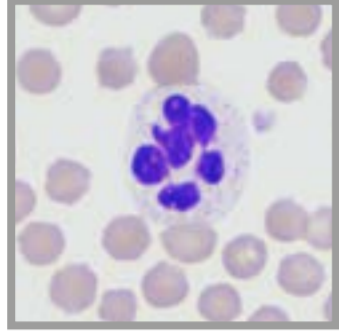

Segmented neutrophil granulocyte, sheep



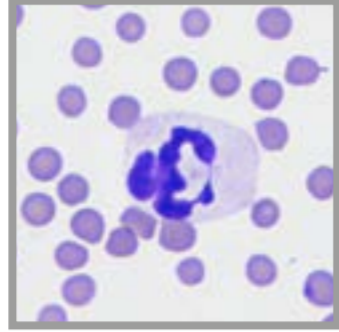

Segmented neutrophil granulocyte, goat



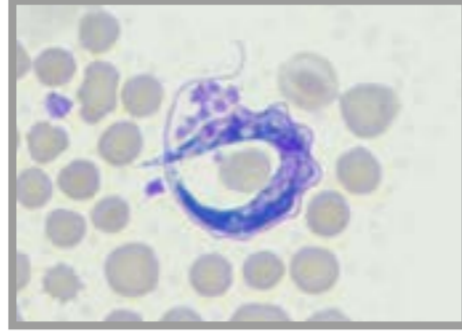

Trypanosomes, bovine



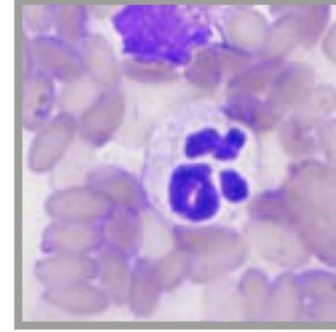

Segmented neutrophil granulocyte, alpaca



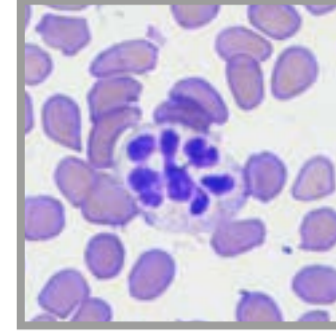

Hypersegmented neutrophil granulocyte, reindeer



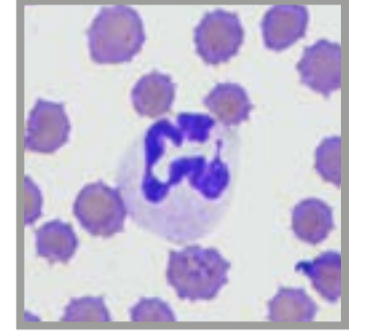

Segmented neutrophil granulocyte, pig



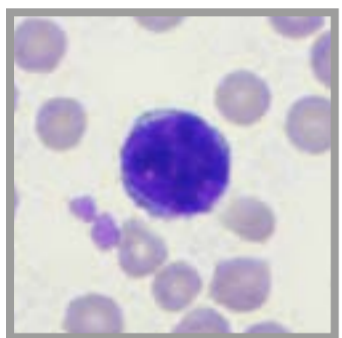

Standard lymphocyte, bovine



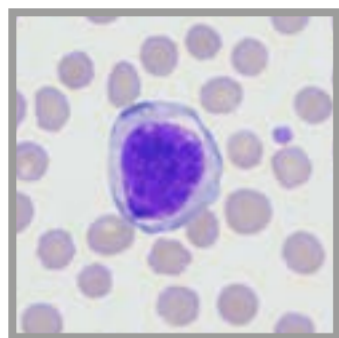

Reactive lymphocyte, sheep



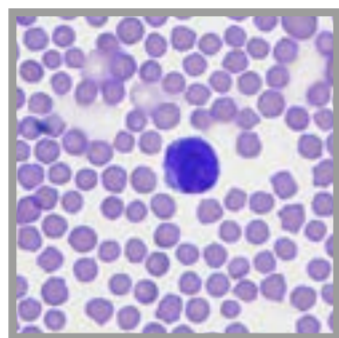

Standard lymphocyte, goat



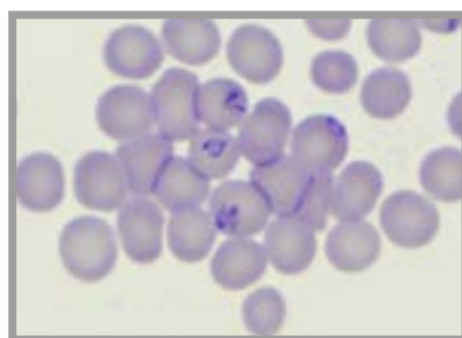

Babesia, bovine



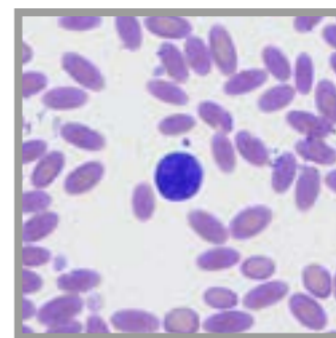

Standard lymphocyte, alpaca



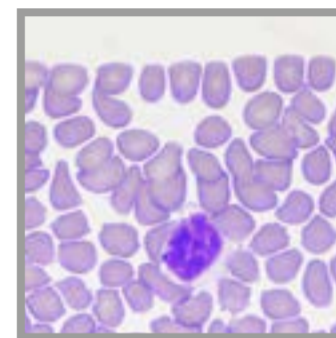

Standard lymphocyte, reindeer



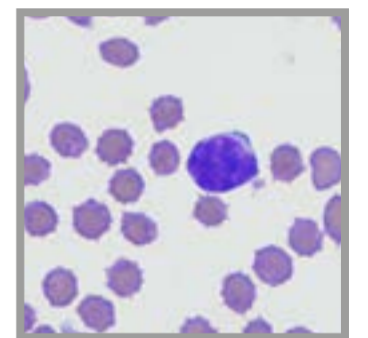

Standard lymphocyte, pig



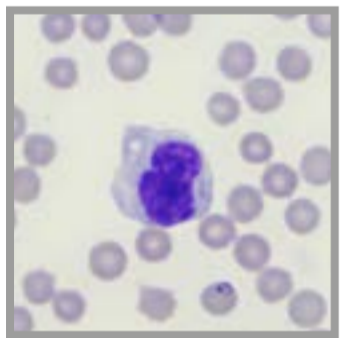

Activated monocyte, bovine



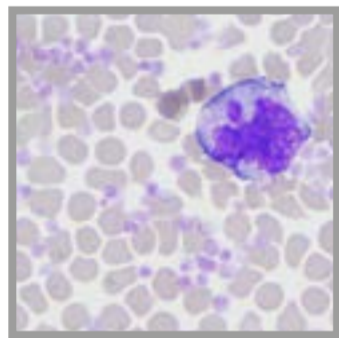

Activated monocyte, sheep



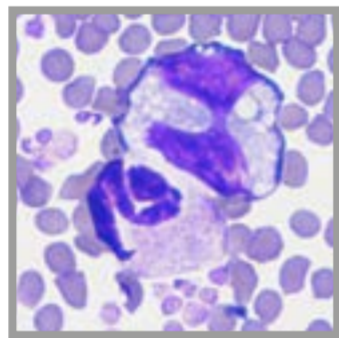

Activated monocyte (top), segmented neutrophil granulocyte (bottom), goat



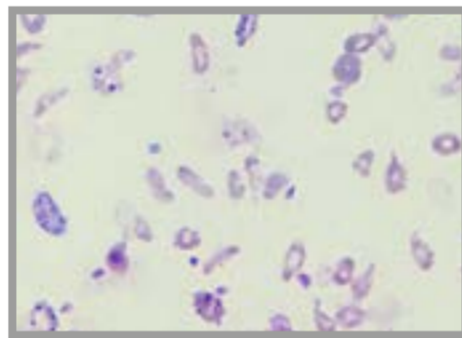

Eperythrozoon, sheep



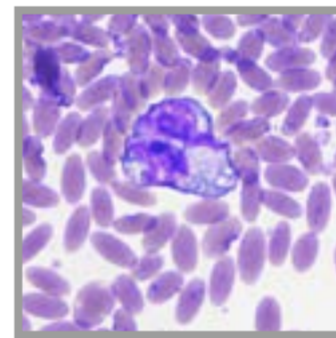

Activated monocyte, alpaca



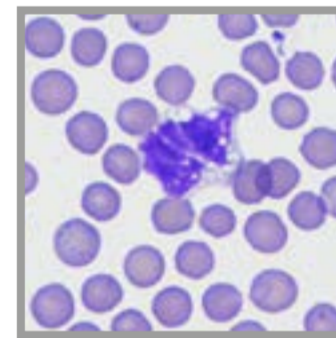

Activated monocyte, reindeer



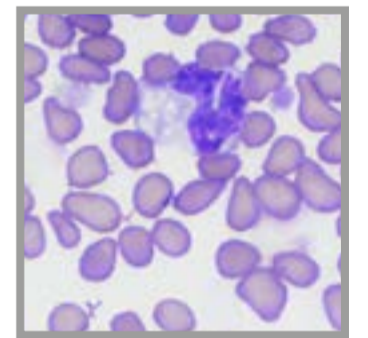

Activated monocyte, pig



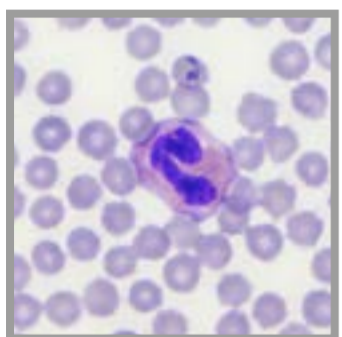

Activated monocyte, pig



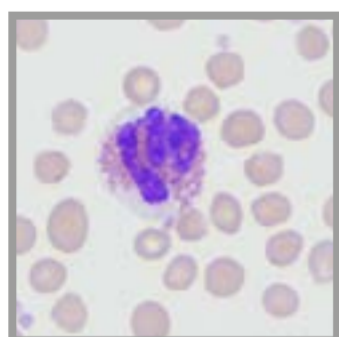

Eosinophil granulocyte, sheep



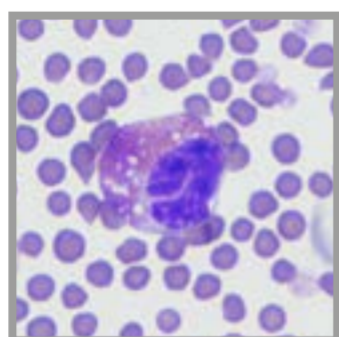

Eosinophil granulocyte, goat



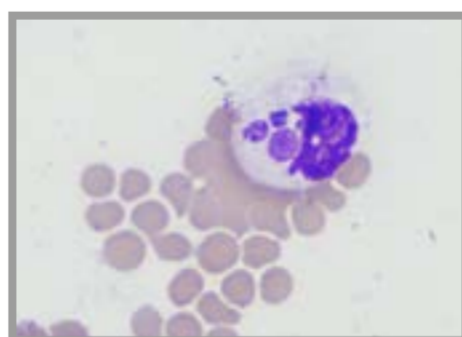

Anaplasma, bovine



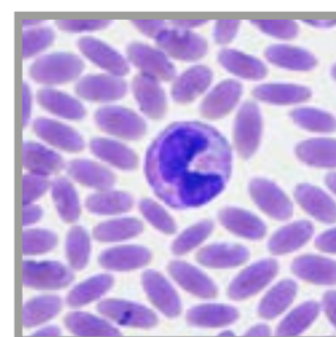

Eosinophil granulocyte, alpaca



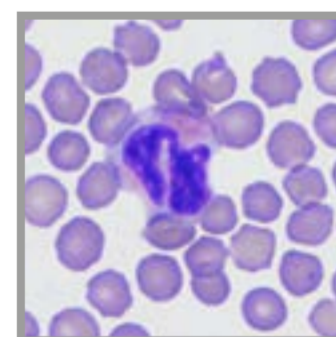

Eosinophil granulocyte, reindeer



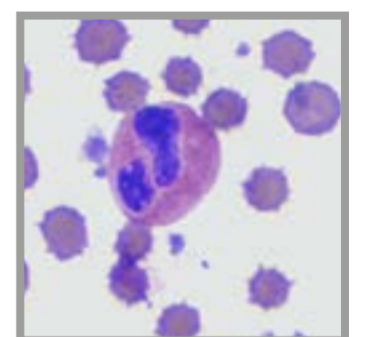

Eosinophil granulocyte, pig



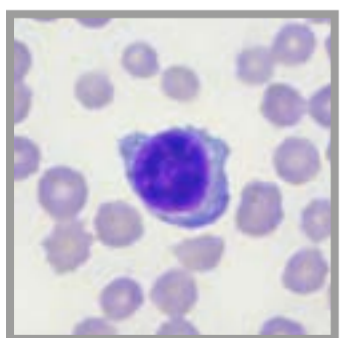

Reactive lymphocyte, bovine



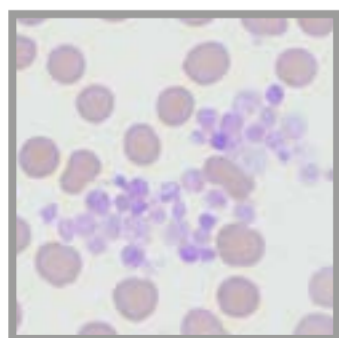

Platelet aggregate, sheep



Erythrocytes, goat



blood smear



staining process



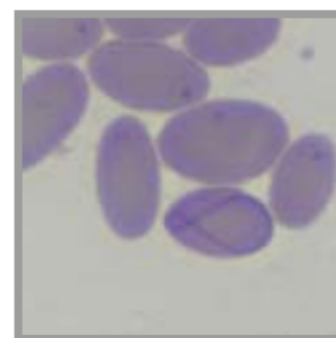

Erythrocyte with Cabot-rings, alpaca



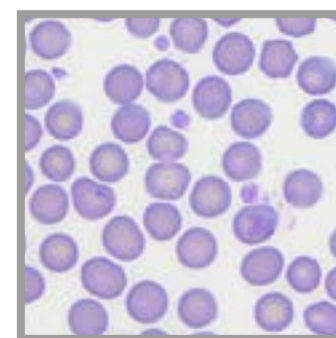

Erythrocyte, reindeer



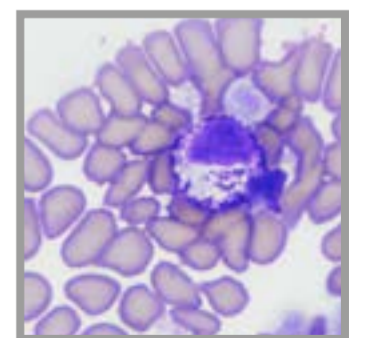

Basophil granulocyte, pig

As of: Juli 2024, Picture credits: Laboklin