HAEMATOLOGY

→ Dog



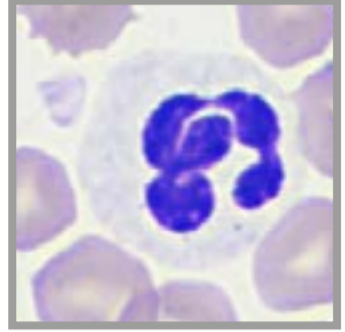

Segmented neutrophil



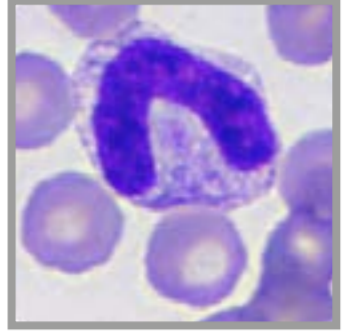

Band neutrophil



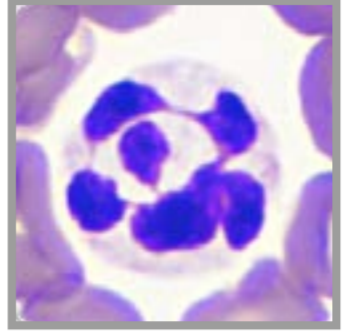

Hypersegmented neutrophil



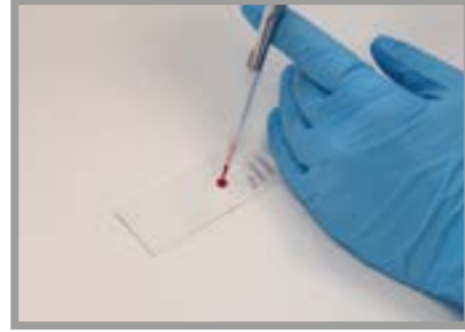

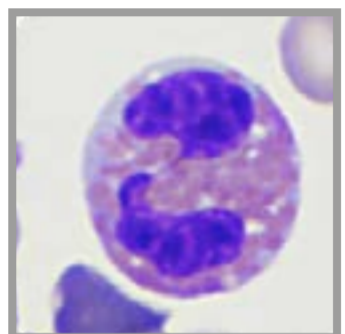

Segmented eosinophil



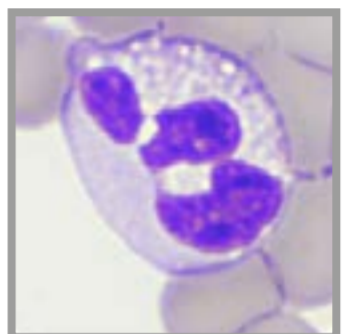

Segmented eosinophil (sighthound)



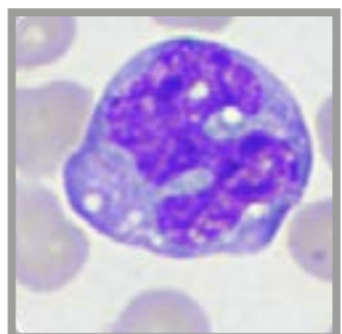

Activated monocyte



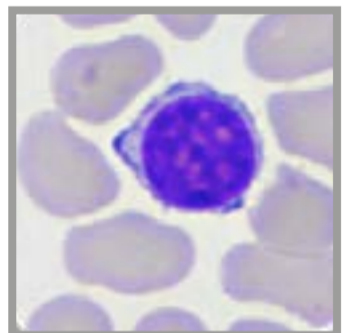

Small lymphocyte



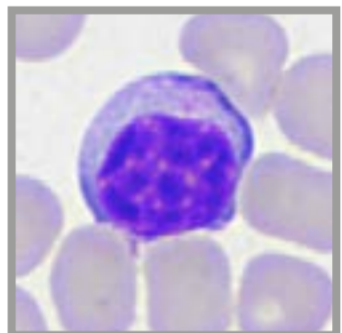

Small reactive lymphocyte



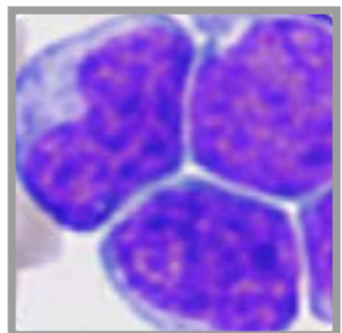

Large, atypical neoplastic lymphocytes



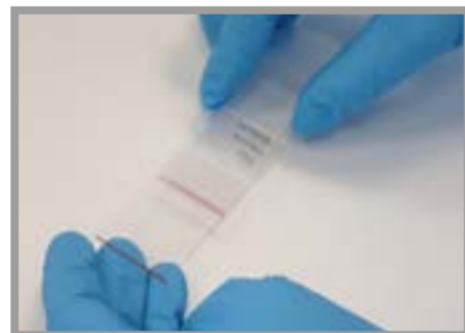

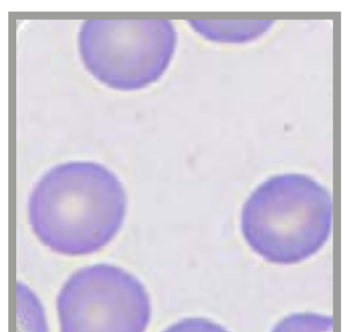

Normal erythrocytes



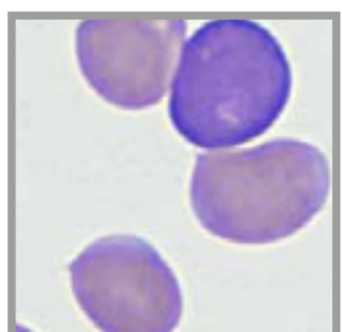

Polychromasia



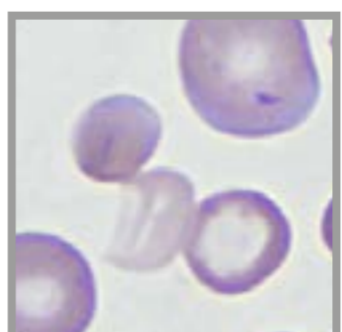

Anisocytosis



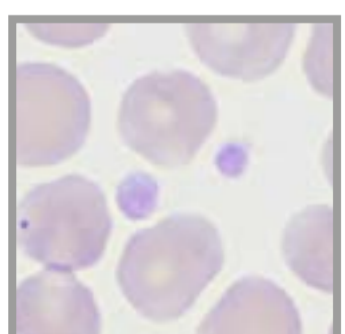

Normal platelets



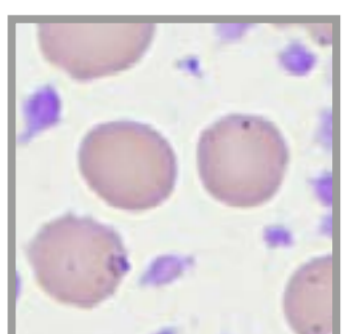

Thrombocytosis



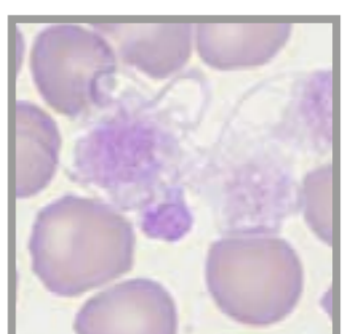

Macroplatelets



→ Cat



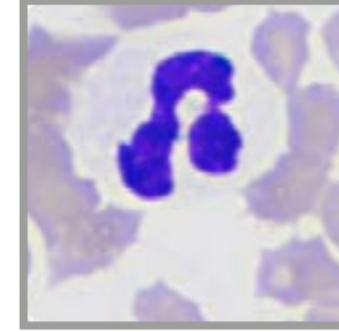

Segmented neutrophil



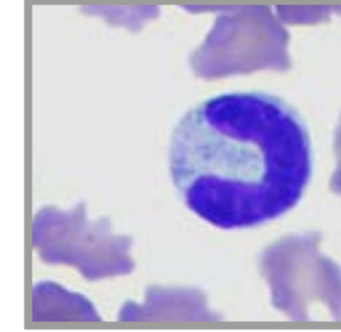

Band neutrophil



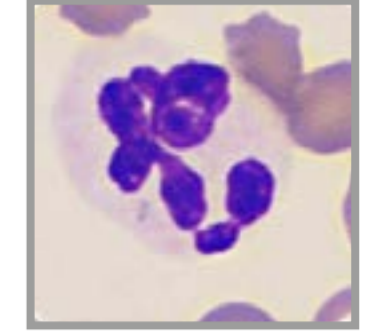

Hypersegmented neutrophil



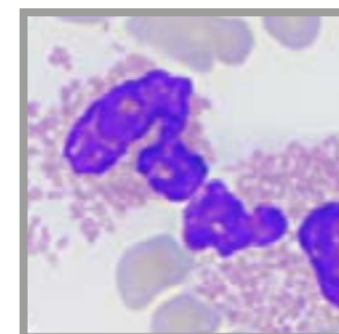

Segmented eosinophils



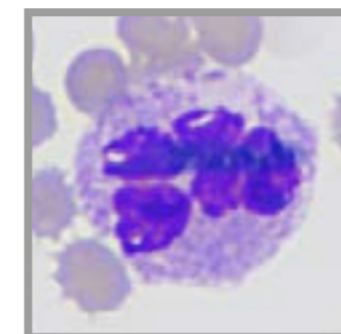

Segmented basophil



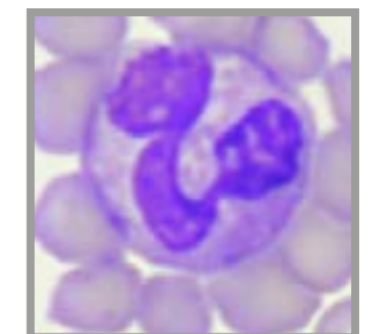

Monocyte



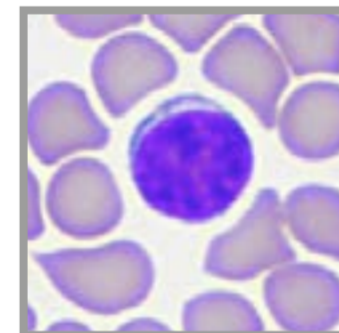

Small, mature lymphocyte



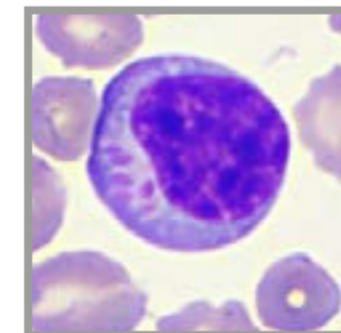

LGL „large granular lymphocyte“



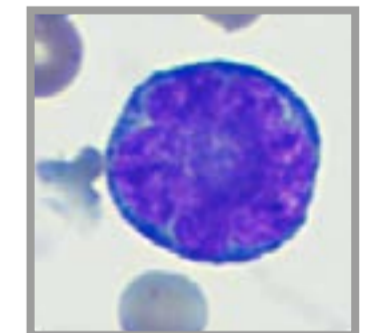

Atypical, likely reactive, medium-sized lymphocyte with intensely basophilic cytoplasm



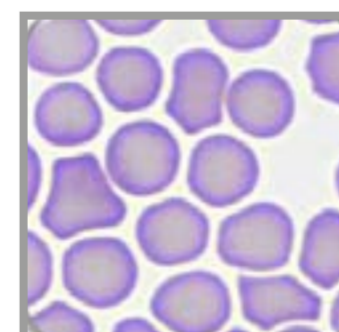

Normal erythrocytes



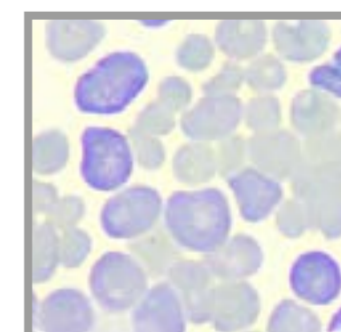

Polychromasia



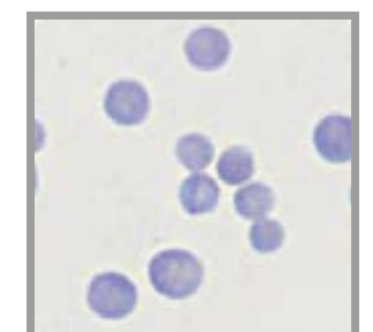

Anisocytosis



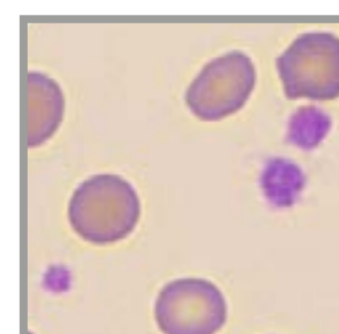

Normal platelets



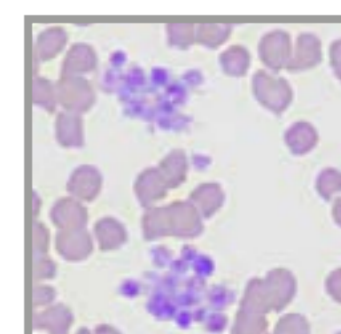

Platelet clumping



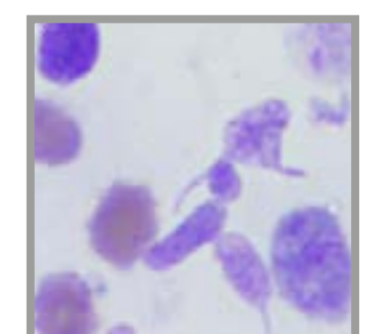

Atypical platelets