CYTOLOGY



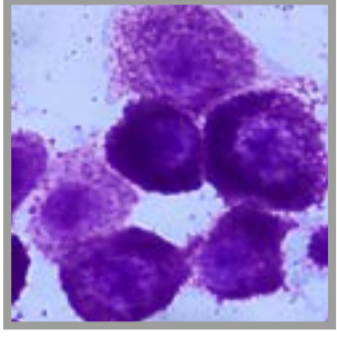

Mast cell tumour, well differentiated, dog

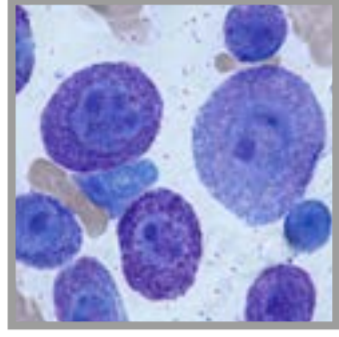

Mast cell tumour, poorly differentiated, dog

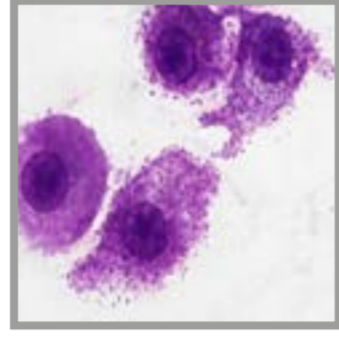

Mast cell tumour, cat

General criteria of malignancy



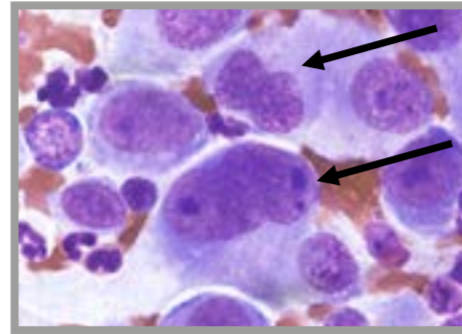

Multinucleation (arrow), anisocytosis and anisokaryosis



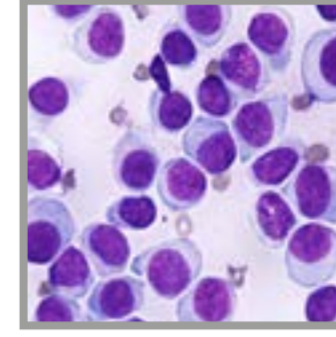

Histiocytoma, dog



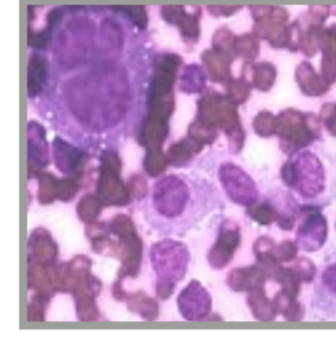

Histiocytic sarcoma, dog



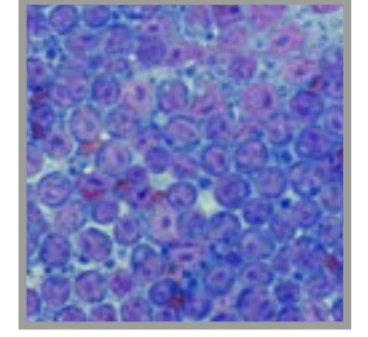

Lymphoma, dog



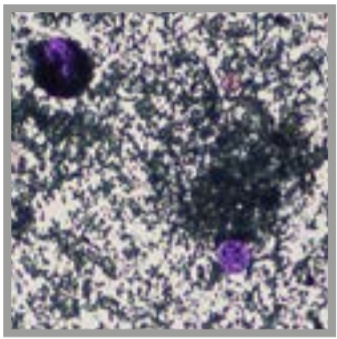

Melanocytoma, dog



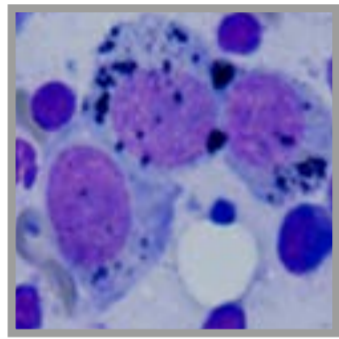

Malignant melanoma, dog



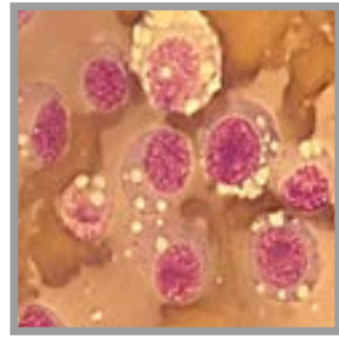

Transmissible venereal tumour, dog



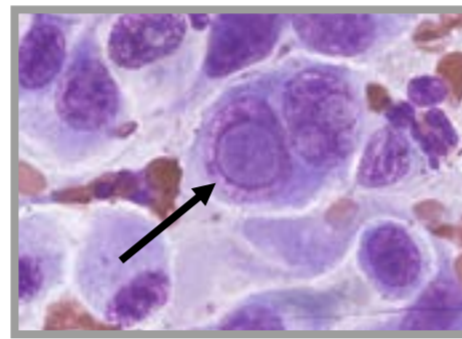

Prominent, atypical nucleoli



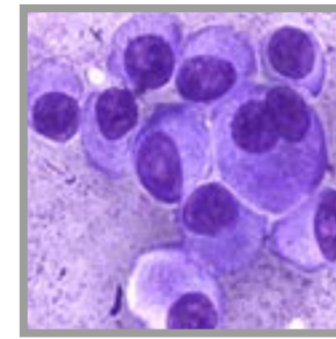

Plasmacytoma, dog



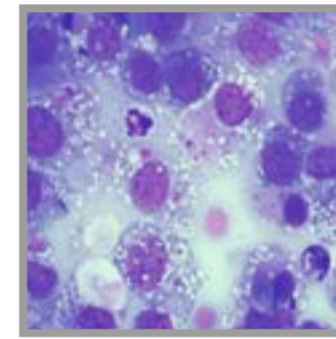

Chemodectoma, cat



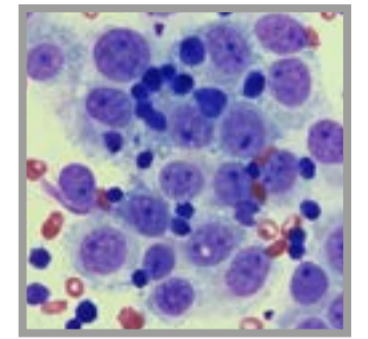

Thymoma, dog



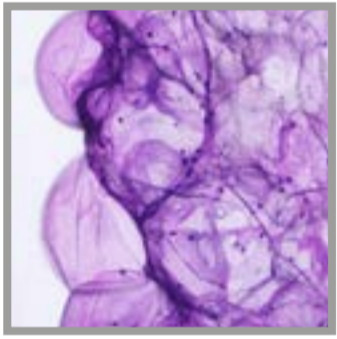

Lipoma, dog



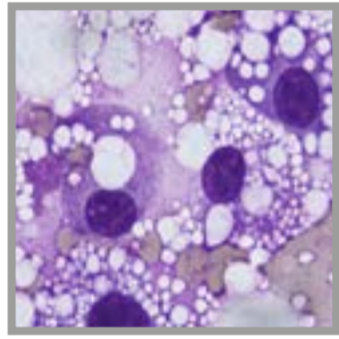

Liposarcoma, dog



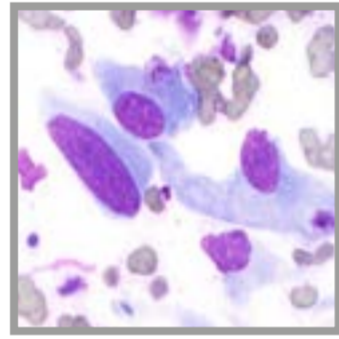

Fibrosarcoma, cat



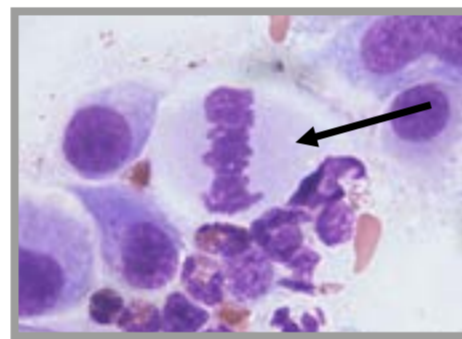

Mitotic figure



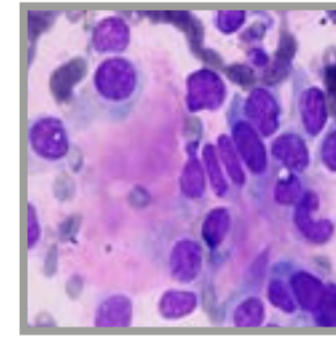

Osteosarcoma, dog



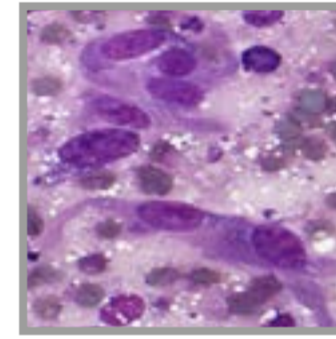

Haemangiosarcoma, dog



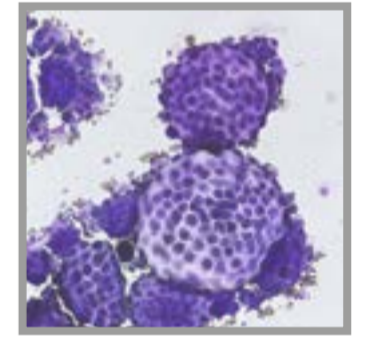

Mesothelioma, cat



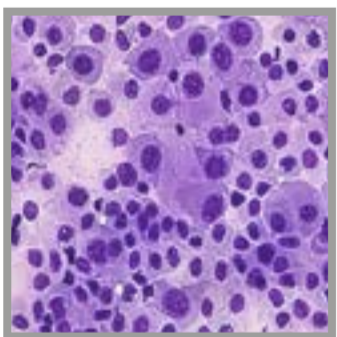

Urothelial carcinoma, dog



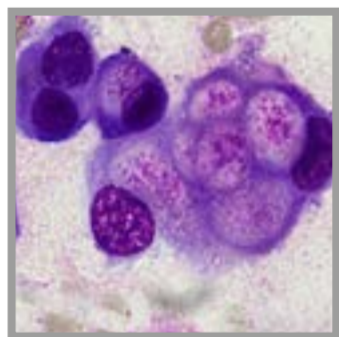

Prostate carcinoma, dog



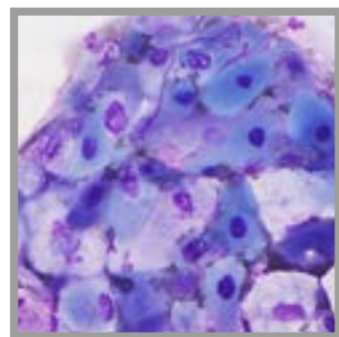

Squamous cell carcinoma, cat



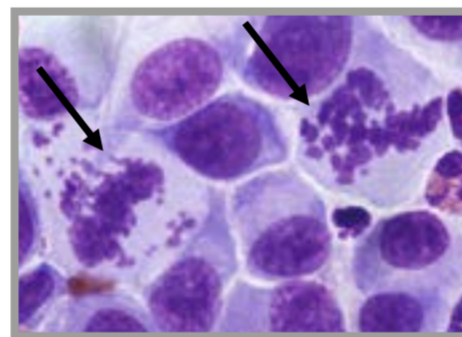

Atypical mitoses



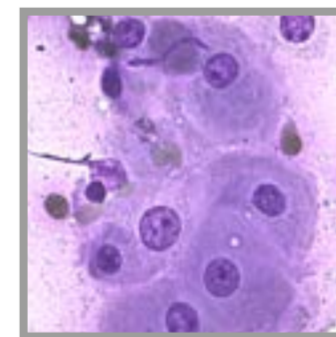

Perianal (hepatoid) adenoma, dog



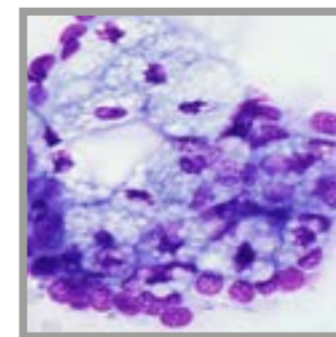

Sebaceous adenoma, dog



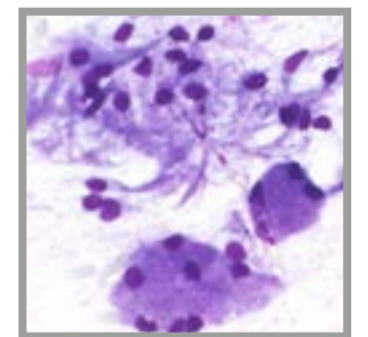

Salivary gland, dog



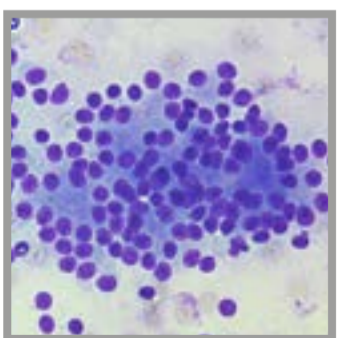

Anal sac apocrine adenocarcinoma, dog



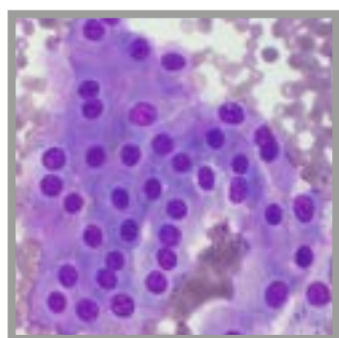

Thyroid carcinoma, dog



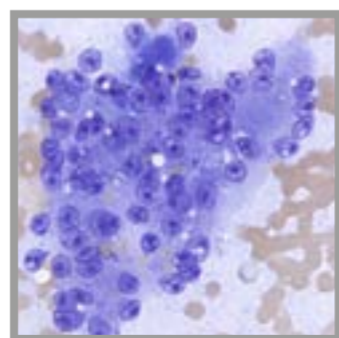

Hepatocellular carcinoma, dog



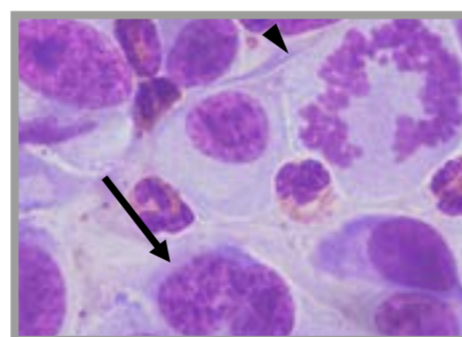

Anisocytosis and anisokaryosis, mitosis (arrowhead), binucleation (arrow)



Cytology poster



Urinary sediment poster



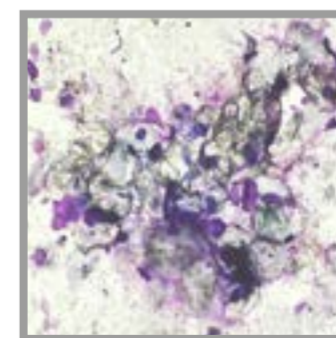

Hair follicle cyst, dog



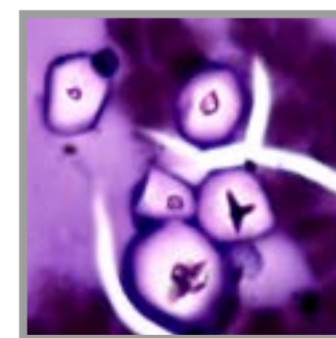

Talcum



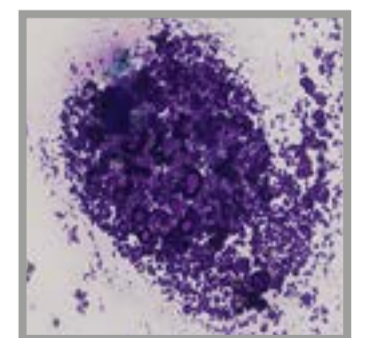

Ultrasound gel