HAEMATOLOGY

→ Birds



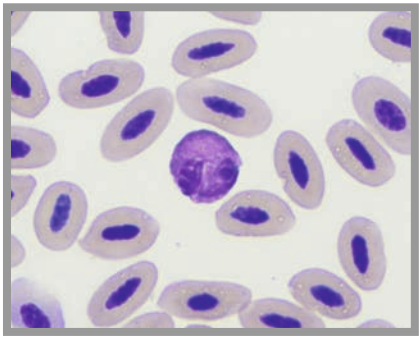

Heterophil granulocyte blue and gold macaw (*Ara ararauna*)



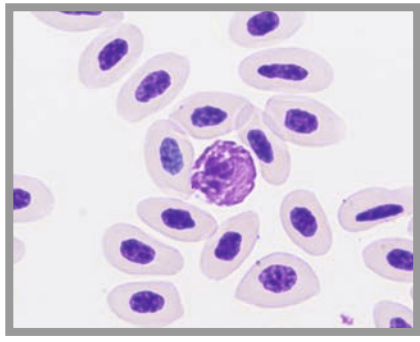

Heterophil granulocyte chicken (*Gallus gallus domesticus*)



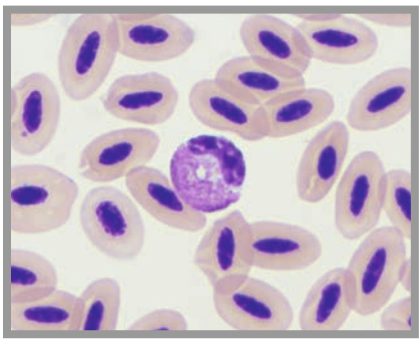

Heterophil granulocyte gerfalcon (*Falco rusticolus*)



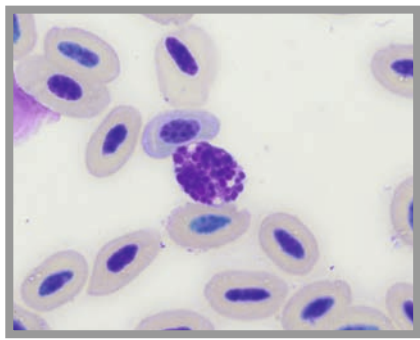

Eosinophil granulocyte blue and gold macaw (*Ara ararauna*)



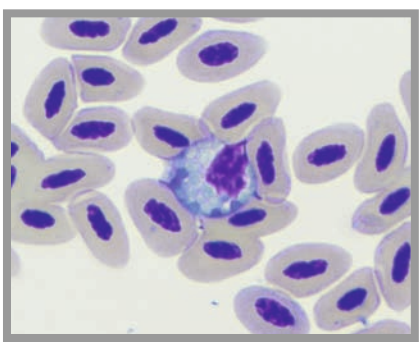

Eosinophil granulocyte African gray parrot (*Psittacus erithacus*)



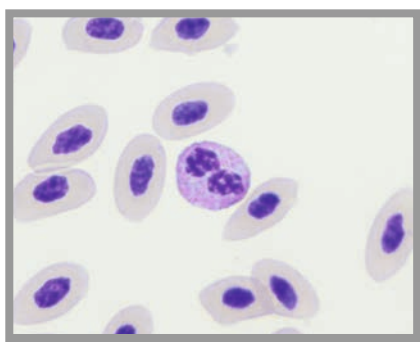

Eosinophil granulocyte chicken (*Gallus gallus domesticus*)



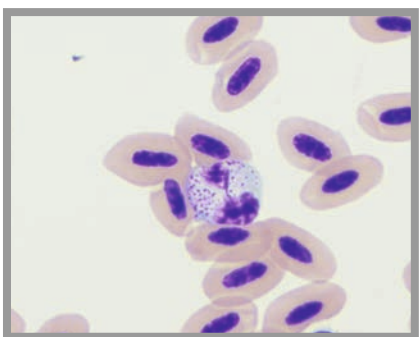

Eosinophil granulocyte gerfalcon (*Falco rusticolus*)



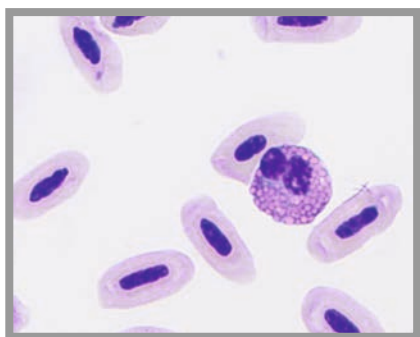

Eosinophil granulocyte white-tailed eagle (*Haliaeetus albicilla*)



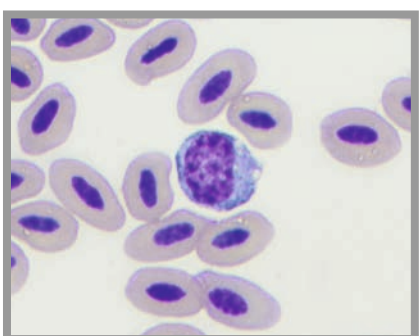

Lymphocyte blue and gold macaw (*Ara ararauna*)



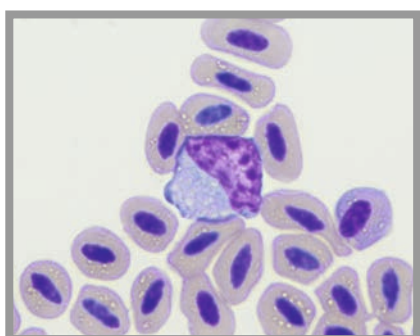

Monocyte blue and gold macaw (*Ara ararauna*)

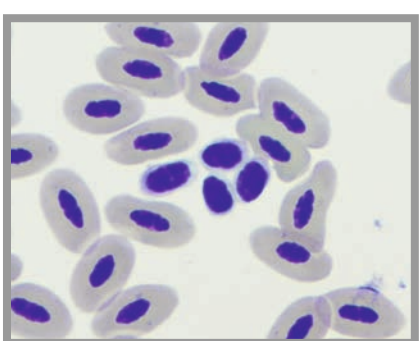

Thrombocyte African gray parrot (*Psittacus erithacus*)

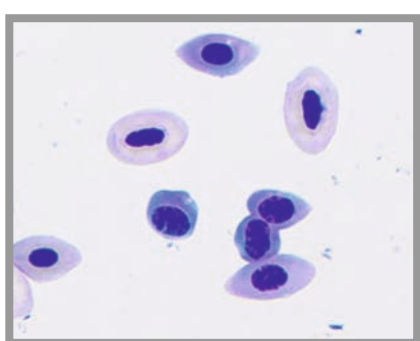

Immature erythrocytes African gray parrot (*Psittacus erithacus*)

Clinical cases



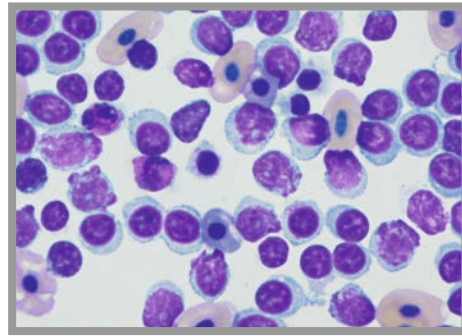

Lymphocytic leukaemia Indian runner duck (*Anas platyrhynchos domesticus*)



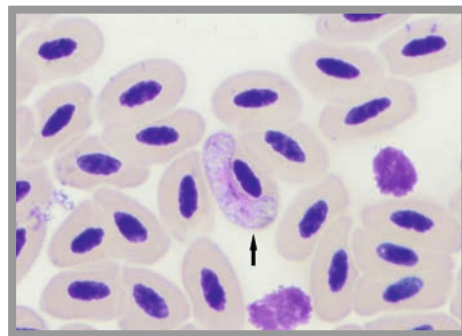

Hemoproteus spp. yellow-legged gull (*Larus michahellis*)



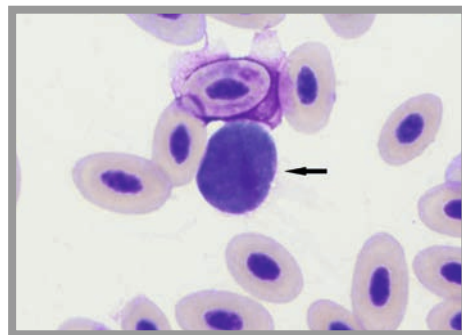

Leukocytozoon spp. common buzzard (*Buteo buteo*)

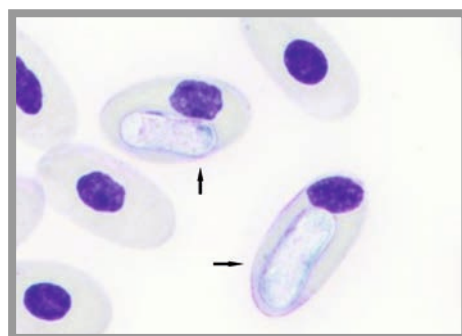

Hemolivia spp. spur-thighed tortoise (*Testudo graeca*)

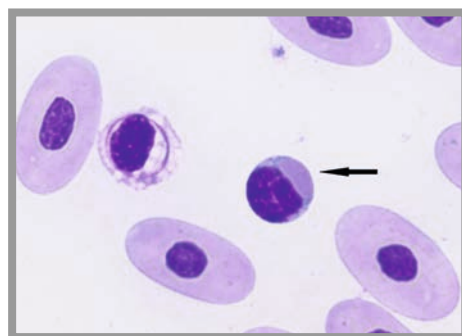

Inclusion body disease (IBD) Boa constrictor (*Boa constrictor*)

→ Reptiles



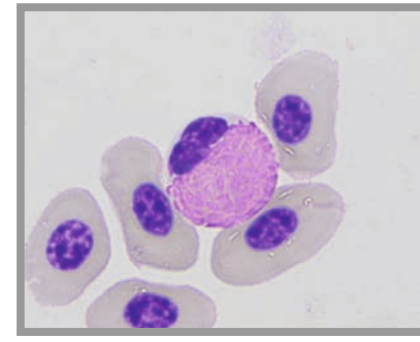

Heterophil granulocyte Hermann's tortoise (*Testudo hermanni*)



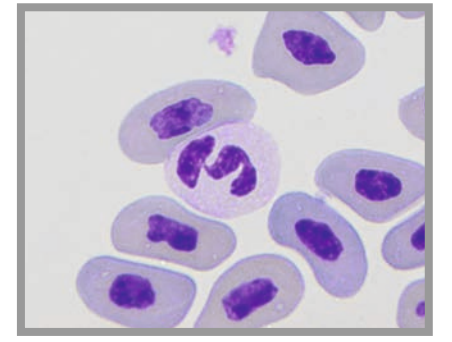

Heterophil granulocyte veiled chameleon (*Chamaeleo calytratus*)



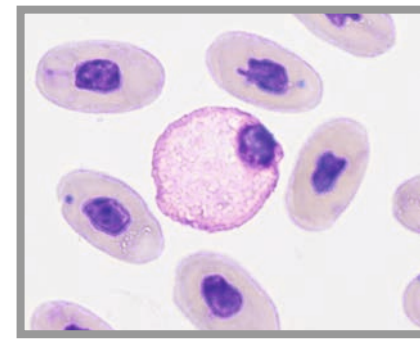

Heterophil granulocyte common tree boa (*Corallus hortulanus*)



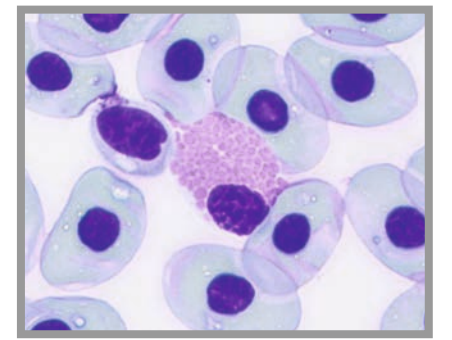

Eosinophil granulocyte box turtle (*Terrapene carolina*)



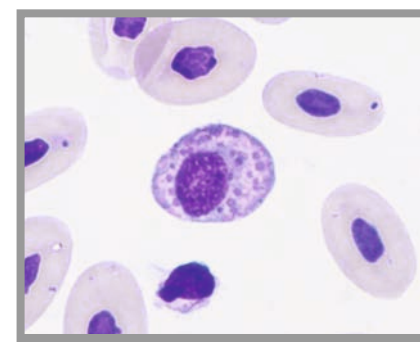

Eosinophil granulocyte bearded dragon (*Pogona vitticeps*)



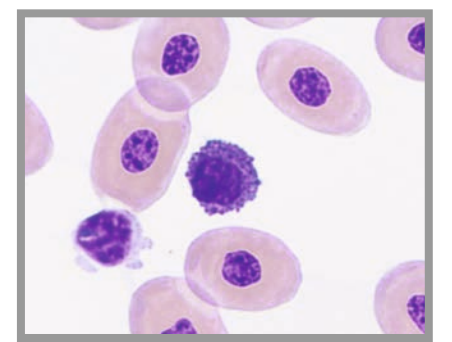

Eosinophil granulocyte western diamondback rattlesnake (*Crotalus atrox*)



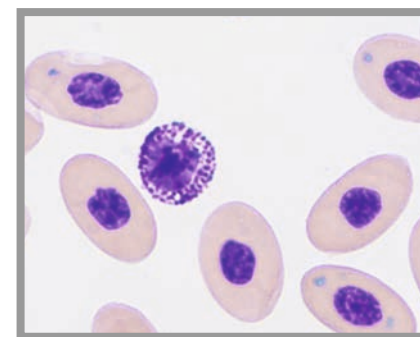

Basophil granulocyte box turtle (*Terrapene carolina*)



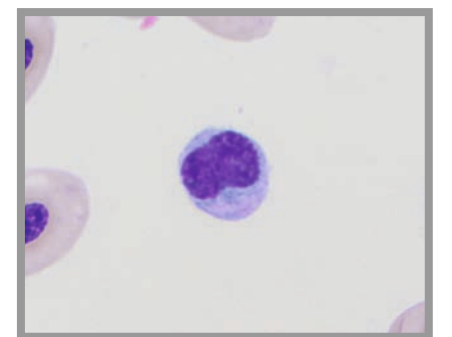

Lymphocyte Hermann's tortoise (*Testudo hermanni*)



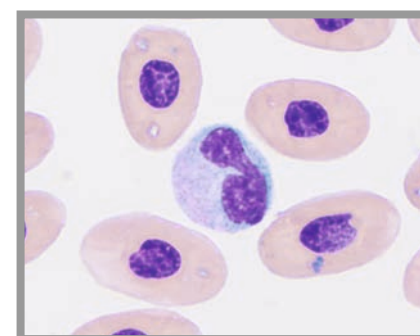

Monocyte box turtle (*Terrapene carolina*)



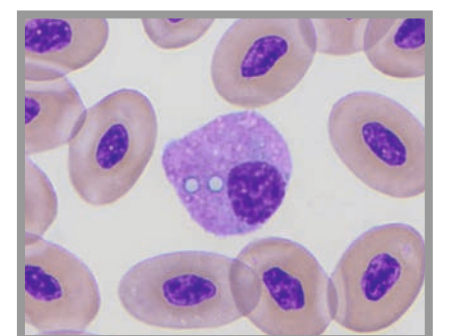

Azurophil granulocyte western diamondback rattlesnake (*Crotalus atrox*)



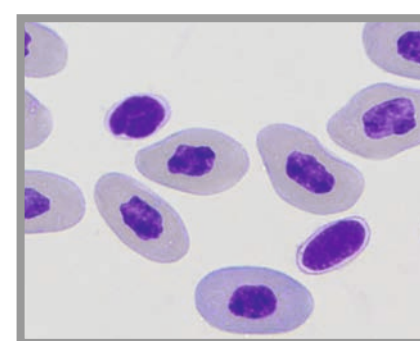

Thrombocytes veiled chameleon (*Chamaeleo calytratus*)



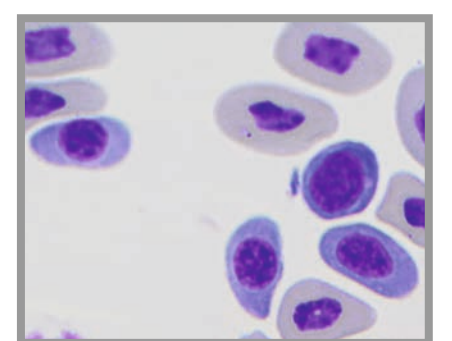

Immature erythrocytes veiled chameleon (*Chamaeleo calytratus*)

As of: September 2022, Picture credits: Laboklin