Haematology LABOKLIN

Small Mammals



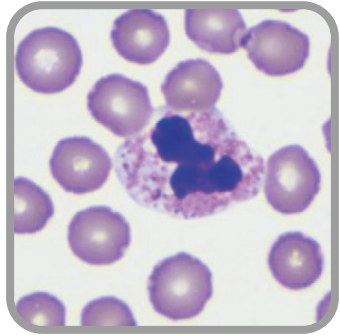

Segmented heterophil rabbit



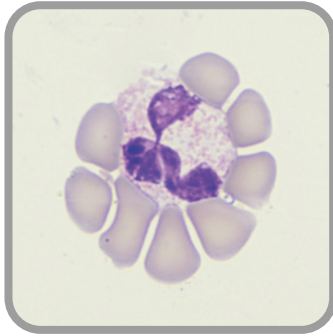

Segmented heterophil guinea pig



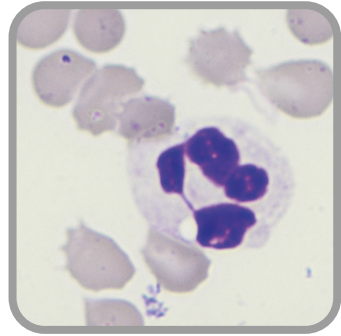

Segmented neutrophil ferret



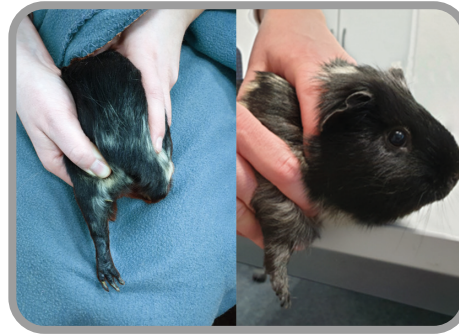

Sites for venipuncture, guinea pig:
Left: lateral saphenous vein
Right: cephalic vein



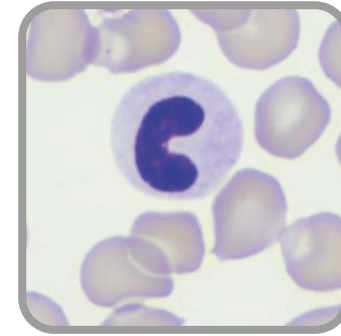

Band neutrophil ferret



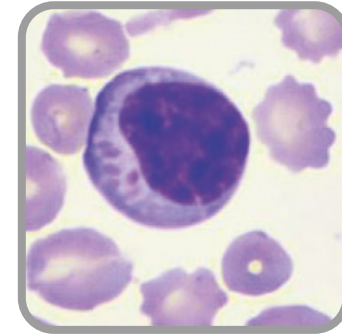

„Large granular lymphocyte“ guinea pig



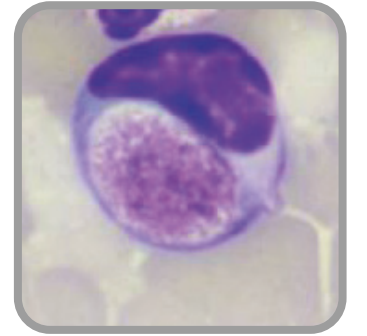

Lymphocyte with a Kurloff body guinea pig



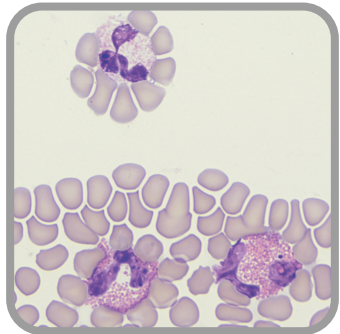

Heterophil (top), eosinophils (bottom) guinea pig



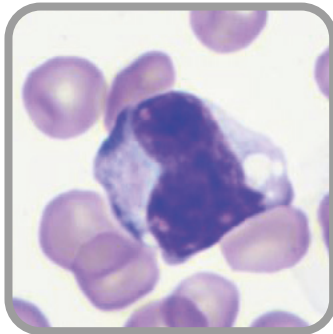

Activated monocyte rabbit



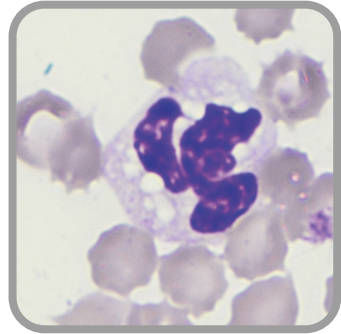

Monocyte ferret



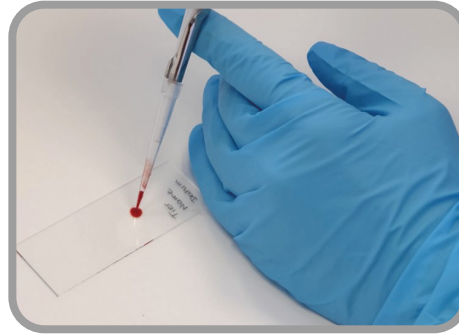

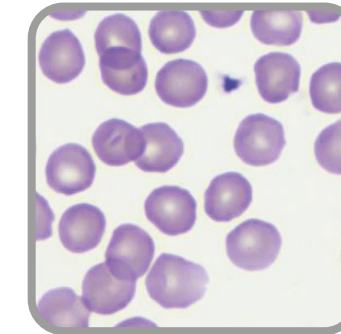

Normal erythrocytes rabbit



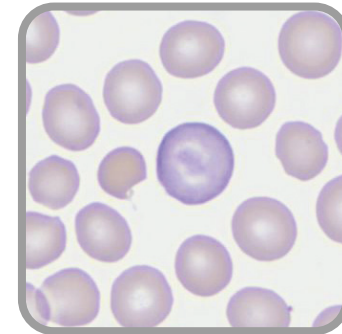

Anisocytosis, polychromasia rabbit



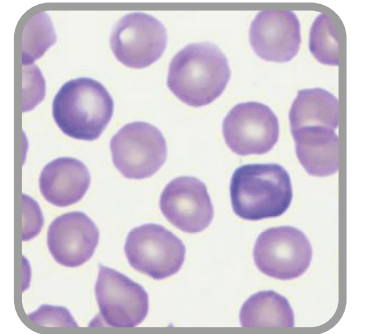

Polychromasia rabbit



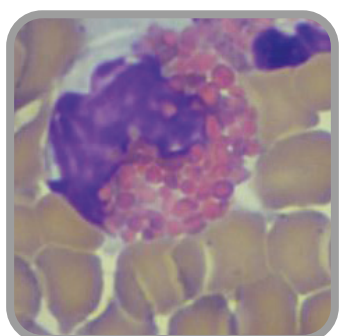

Eosinophil rabbit



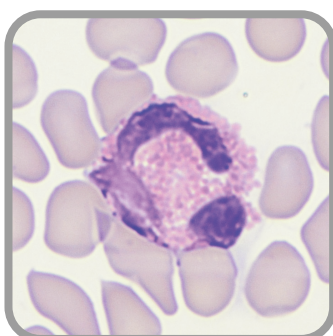

Eosinophil guinea pig



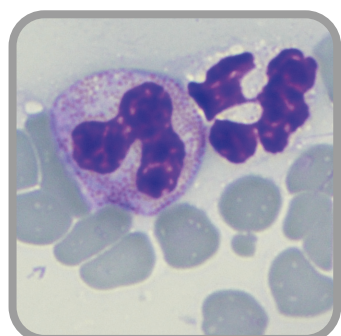

Eosinophil ferret



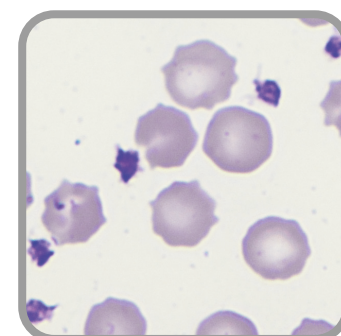

Platelets ferret



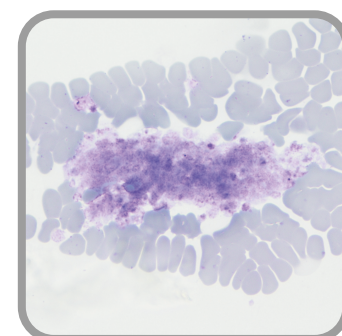

Platelet clumping ferret



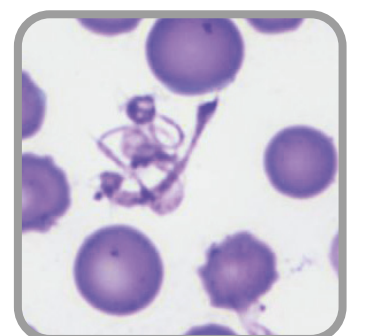

Atypical platelets guinea pig



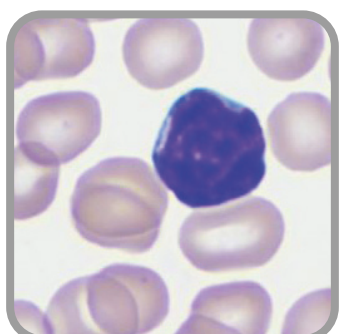

Small normal lymphocyte guinea pig



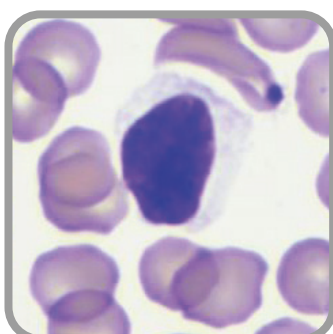

Small reactive lymphocyte rabbit



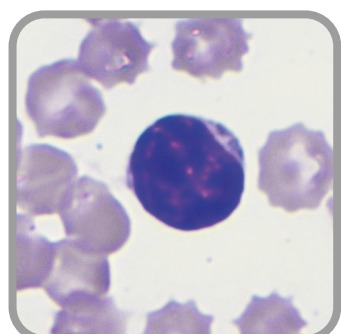

Normal lymphocyte ferret



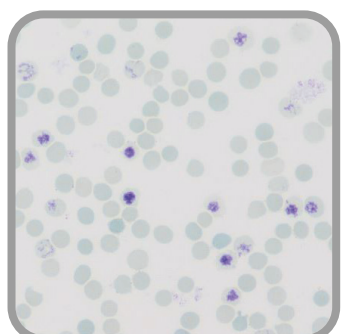

Reticulocytes low magnification rabbit



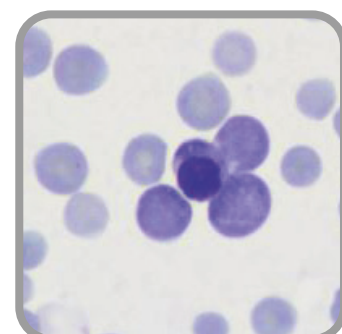

Rubricyte rabbit



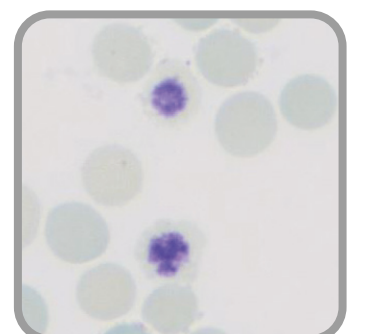

Reticulocytes group I rabbit



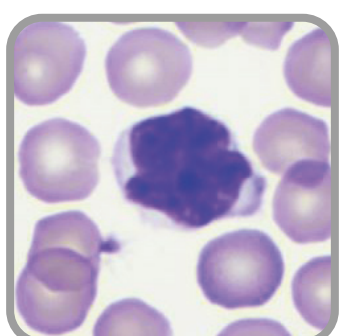

Atypical, likely reactive, lymphocyte with indented nuclei rabbit



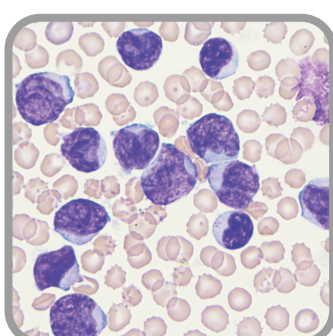

Stage V lymphoma, large, atypical neoplastic lymphocytes guinea pig

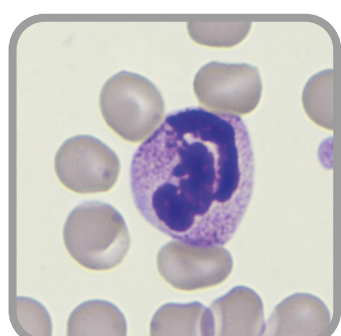

Basophil guinea pig

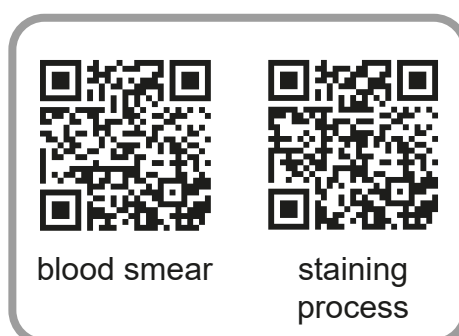

blood smear

staining process



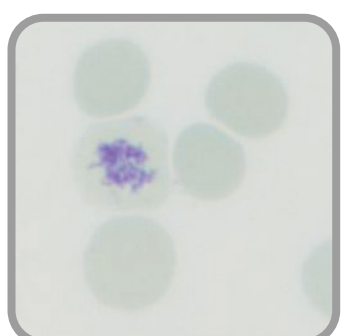

Reticulocytes group II rabbit



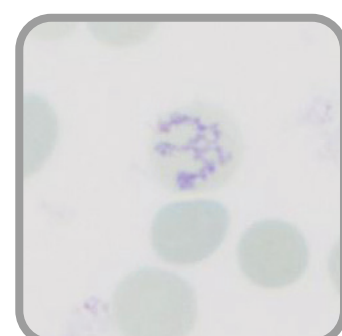

Reticulocytes group III rabbit



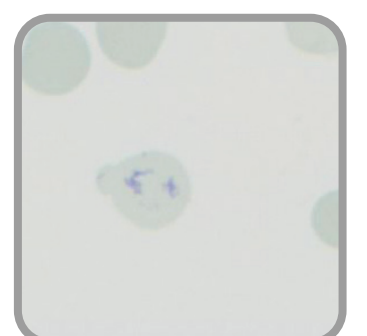

Reticulocytes Group IV rabbit

www.laboklin.com

As of: November 2019

D-97688 Bad Kissingen • Steubenstraße 4
Tel. +49-971/7 20 20 • Fax +49-971/6 85 46
E-mail: info@laboklin.com • www.laboklin.com